

Trauma of Peripheral Nerves

Last updated: September 5, 2017

PATHOPHYSIOLOGY, CLASSIFICATION 1
 Mechanisms of injury 3
 Traumatic Neuroma 3
CLINICAL FEATURES 3
 Time course 3
EVALUATION 3
 ELECTROPHYSIOLOGIC TESTING 4
 EMG 4
 Nerve conduction studies 4
 OPTIONAL TESTING 4
MEDICAL TREATMENT 4
SURGICAL TREATMENT 4
TREATMENT OF (PAINFUL) TRAUMATIC NEUROMA 4
RESEARCH ASPECTS 4

NEUROTIZATION - nerve regeneration after its division

- most common injury is from *blunt trauma* and *penetrating missiles*.

PATHOPHYSIOLOGY, CLASSIFICATION

REACTION TO INJURY & REGENERATION → see p. A5 >>

Important quality of PNS (vs. CNS) is remarkable ability to recover after injury through axon regeneration and remyelination!

Mechanical nerve injuries are classified:

Seddon (1943)	Sunderland (1951)	Myelin	Axon	Endo-	Peri-	Epi-	Recovery
Neurapraxia	1°	±					Within days-weeks
Axonotmesis	2°	+	+				1 mm / day (s. 1 in / mo) *
Neurotmesis	3°	+	+	+			No spontaneous recovery**
	4°	+	+	+	+		
	5°	+	+	+	+	+	

*rate decreases with increasing distance from cell body:
 above elbow/knee - 3 mm/d
 between elbow and wrist or knee and ankle - 1.5 mm/d
 below wrist or ankle - 0.5 to 1 mm/d

**after successful surgery, recovery proceeds as in axonotmesis, but *time to pass scar can be prolonged!*

- nerves that do not regenerate well:
 1) long nerves
 2) nerves to fine muscles (high axon-to-myocyte rate)

Classification according to **Seddon** (1943):

A. **NEURAPRAXIA** - **myelin** damage, **axon** intact* - **conduction block** at site of lesion**; distal fibers do not degenerate (no denervation!); conduction block is fully & rapidly reversible.
 *no histological abnormality or segmental demyelination
 **but proximal & distal conduction is normal

N.B. proximal and distal recovery is simultaneous!

- examples: Saturday night palsy, tourniquet paralysis.
- B. **AXONOTMESIS** - **axons** are interrupted but **endoneurium, Schwann cell tubes, connective tissue** are intact.
- NEURON CELL BODY undergoes either **apoptosis** or **chromatolysis** (preparation for regeneration).
 – incidence of apoptosis in dorsal root ganglion neurons following axonotmesis is 20-50%
 - AXON:
 – distal segment: **wallerian degeneration** (starts in a few hours).
 – proximal stump: **die-back** (to at-least next node of Ranvier) → **regenerative response** see p. A5 >>
 - axon invariably returns to end organ it originally innervated; recovery will proceed proximal → distal at 1 mm / day.
 - **obstacles to regeneration**: ¹⁾collapse and ultimate obliteration of Schwann cell endoneurial tubes*, ²⁾end-organ “loses” ability to receive nerve fiber input (e.g. muscle atrophy)
 *starts in weeks (even with axon regeneration, axon caliber and myelination smaller than before)

C. **NEUROTOMESIS** - **axon, myelin, and connective tissue components** are damaged:
 a) preserved continuity of epineurium (→ intraneural fibrosis, **NEUROMA IN CONTINUITY**).
 b) nerve severed completely (→ **STUMP NEUROMA**).
 • at site of injury – **traumatic degeneration**; distally **wallerian degeneration** occurs; recovery occurs only if nerve ends are brought together!



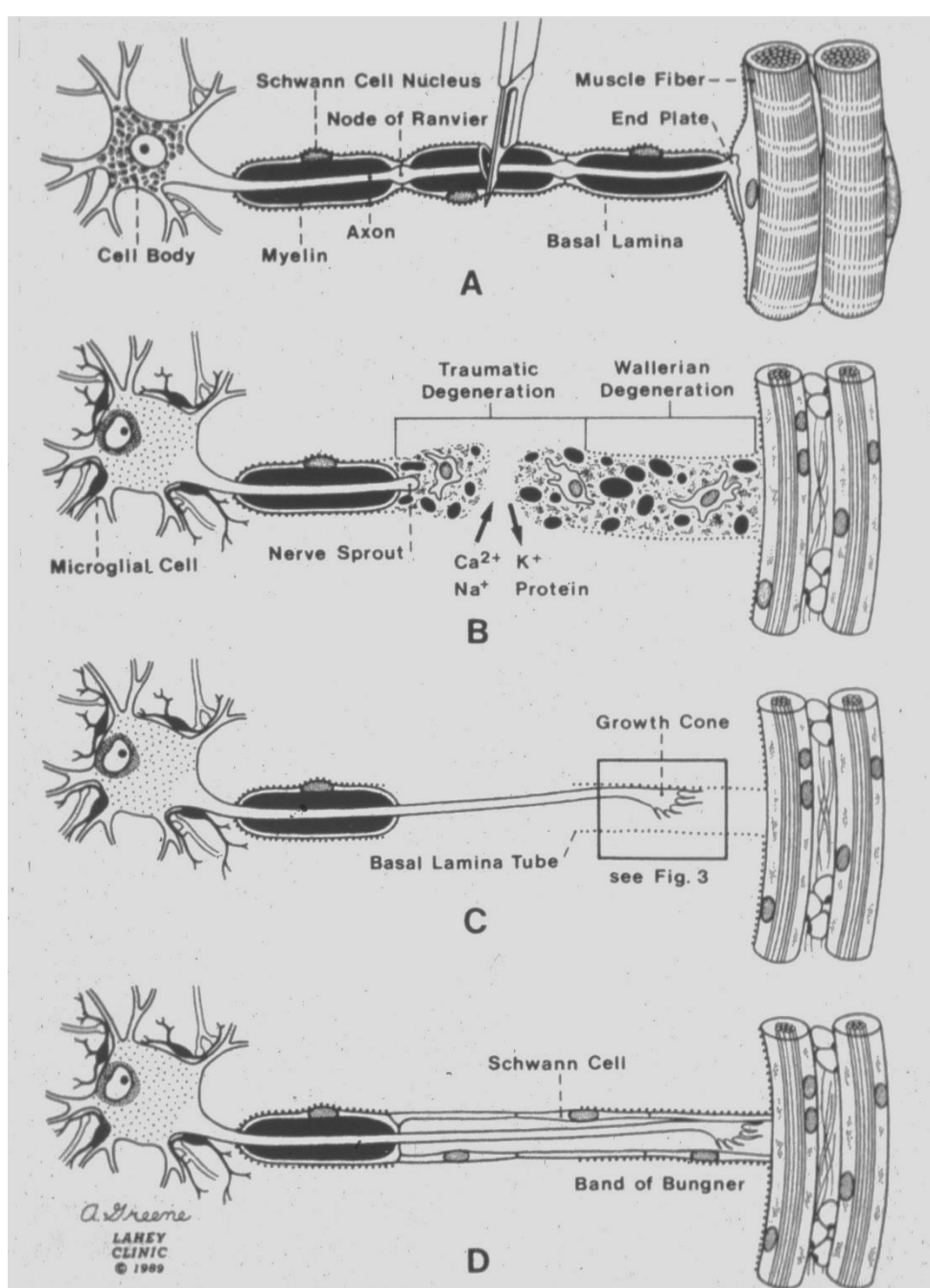

N.B. unlike cellular repair in other areas, response of peripheral nerve to injury does not involve mitosis and cellular proliferation.

Sunderland (1951) further categorized nerve injuries according to degree:

1° injury = NEURAPRAXIA.

2° injury = AXONOTMESIS.

3-5° injury = NEUROTOMESIS:

3° injury - some disorganization of internal structure of fascicles (loss of continuity of **ENDONEURAL** tubes, **perineurium** intact) - some regenerating axons are no longer confined to tubes they originally followed → new **anomalous patterns of innervation, intrafascicular fibrosis**; recovery may be incomplete.

4° injury - continuity of nerve trunk (**epineurium**) persists, but its internal structure (**PERINEURIUM**) is severely disrupted - **organized regeneration is unlikely** (involved segment is converted into tangled strand of connective tissue, Schwann cells, and regenerating axons → **neuroma in continuity**).

5° injury - **EPINEURIUM** disrupted → perineural scarring, **stump neuroma**.

6th category (MacKinnon and Dellon, 1988) - combination of above injuries.

Caricature of nerve injury levels related to train (rails = nerve fiber, track = endoneural tube, train = electric impulse traveling along fiber, electric wire = micro-vessels providing blood supply to nerve):

Type	Functional disorder	Anatomical/pathophysiological basis	Prognosis/recovery	Diagram (see footnote)
Physiological conduction block, type a ¹	Local conduction block,	Intraneural circulatory arrest. Metabolic (ionic) block with no nerve fibre pathology	Immediately reversible	
Physiological conduction block, type b ¹	Local conduction block,	Intraneural edema. Metabolic block with little or no nerve fibre pathology. Increased endoneurial fluid pressure (EFP)	Reversible within days or weeks	
Seddon	Sunderland			
Neurapraxia	1	Local conduction block. Motor function and proprioception mainly affected. Some sensation and sympathetic function may be preserved ²	Reversible within weeks to months	
Axonotmesis	2	Loss of nerve conduction at level of injury and within distal nerve segment	Loss of axonal continuity, wallerian degeneration. Endoneurial tubes preserved	Recovery requires axonal regeneration. Correct orientation of growing fibres since endoneurial tubes are preserved. Correct targets will be reinnervated
Neurotmesis	3	Loss of nerve conduction at level of injury and within distal nerve segment	Loss of axonal continuity and endoneurial tubes; perineurium intact	Endoneurial pathways disrupted and disoriented, bleeding and oedema lead to scarring. Axonal misdirection. Poor prognosis. Surgery may be required
	4	Loss of nerve conduction at level of injury and within distal nerve segment	Loss of axonal continuity, endoneurial tubes and perineurium. Epineurium intact	Rupture and total disorganization of guiding elements of the nerve trunk. Intraneural scar formation. Axonal misdirection. Poor prognosis. Surgery required
	5	Loss of nerve conduction at level of injury and within distal nerve segment	Transection or rupture of entire nerve trunk	Recovery requires surgical adaptation and co-aptation of nerve ends. Prognosis dependent on the nature of the injury as well as local and general factors

¹Not included in Seddon's or Sunderland's classifications.

²According to Seddon 1972.

- **physiological conduction block** - local energy supply is interrupted: train cannot move in spite of intact nerve fiber; moment energy supply is restored (electric wire repair), train starts moving again; if electric wire system is more severely damaged (falling tree) - repair takes longer, still, rail is intact.
- **neurapraxia** - train is stopped because of local damage to rail (demyelinating block), while more distal parts of rail, as well as energy supply system, remain intact; local repair takes up to 6-8 weeks.

- **axonotmesis** - rail is damaged and has disappeared distal to level of injury; track is still intact and new rails can easily be laid in correct position.
- **neurotmesis** - rail as well as track are destroyed; result is great deal of misdirection.

MECHANISMS OF INJURY

1. **Compression** (e.g. carpal tunnel syndrome, disk herniation).
 2. **Contusion**.
 3. **Laceration** - may divide whole nerve or only portion of fascicles.
 4. **Stretching**; internal anatomy of nerves permits nerve to stretch 10-20% before structural damage occurs; in severe cases nerve root(s) may be **avulsed** from spinal cord.
 5. **Thermal injury**
 - transient freezing → mild conduction blocks ÷ wallerian degeneration.
 6. **Ischemic injury** (e.g. due to swelling of muscles); PNS is relatively resistant to ischemia.
 7. **Injection injury** (esp. *radial nerve* in arm, *sciatic nerve* in buttock); if injection is not aborted when patient reports pain with needle introduction, serious injury with painful neuroma may result.
- GSW to thigh – if sciatic nerve is damaged, typically it is **peroneal distribution** (tethered at fibular head) with **tibial distribution** spared.

TRAUMATIC NEUROMA

- axons, even in absence of correctly positioned distal segments, continue to grow; if **scar tissue blocks** their entrance into distal nerve portion → mass of tangled randomly oriented axonal processes (NEUROMA).
N.B. neuroma is not neoplasm!
- macroscopically – oblong, gray, firm, unencapsulated mass.
- each axon is surrounded by organized layers containing Schwann cells, fibroblasts, and perineurial cells.
- clinically – persistent hyperesthesia, tenderness.

Traumatic neuroma showing disordered orientation of nerve fiber bundles (purple) intermixed with connective tissue (blue):



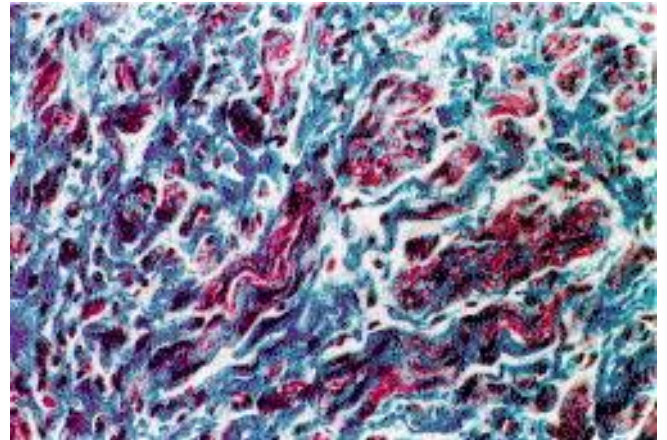

Source of picture: R. S. Cotran "Robbins Pathologic Basis of Disease", 6th ed. (1999); W. B. Saunders; ISBN: 9780721673356 >>

Neuroma in continuity:



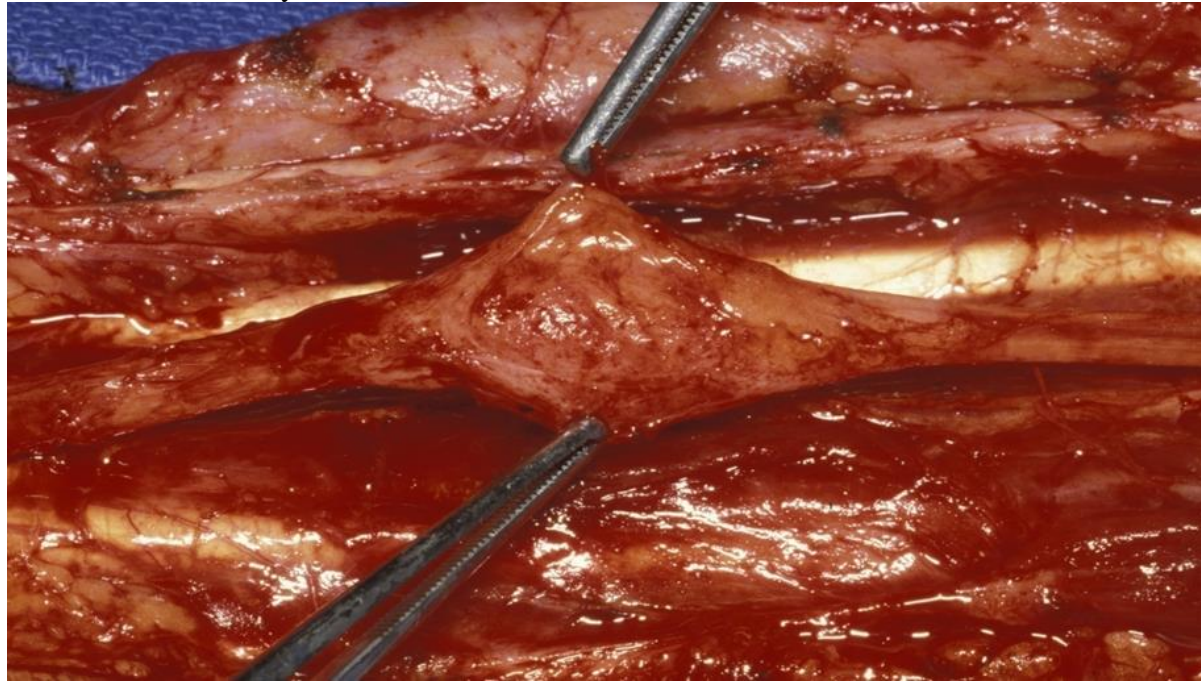

CLINICAL FEATURES

Injury to peripheral nerve may result in:

1. **Loss of function** supplied by nerve.
N.B. deficits after injury may not be present immediately (e.g. may present months after crush injury - when scarring renders nerve dysfunctional).
2. **Painful sequelae:**
 - a) pressure-sensitive traumatic NEUROMA.
 - b) ENTRAPMENT syndromes.
 - c) CAUSALGIA (after incomplete nerve injury). see p. S20 >>

TIME COURSE

All degrees of injury initially clinically appear the same!

- if neurological deficit is **incomplete** - injury is most likely *neurapraxic*.
- if neurological deficit is **complete** - injury may be *neurapraxic*, *axonotmetic*, or *neurotmetic*.

NEURAPRAXIA - complete recovery in hours ÷ weeks.

Recovery:

- pure **motor** or **sensory** nerves recover better than **mixed** nerves.
 - recovery is better in **radial** and **musculocutaneous** nerves (coarse muscles) than in **median** or **ulnar** nerves (fin muscles); **tibial** division fares better than **peroneal** division.
 - high injury of **sciatic** nerve – muscles always degenerate before reinnervation – functional results are always bad!
 - sign of recovery - distally migrating **TINEL'S sign** (lightly tapping along nerve → paresthesias in sensory distribution of nerve) is evidence of **functional recovery of C fibers** (but does not guarantee good functional recovery).
 - if distal aspect of nerve is percussed progressively proximally, level at which sign is first elicited marks most distal point of small fiber regeneration.
 - absence of Tinel's sign distal to injury site 3-4 months post-injury suggests need for nerve exploration.
 - Tinel's sign demonstrates unstable regenerating axon.
- N.B. tapping over injury site itself is meaningless!
N.B. distally migrating Tinel's sign or recovery of autonomic function in absence of sensory or motor recovery requires surgical exploration!!!

EVALUATION

Determine:

- 1) **type** of injury
- 2) **time** injury occurred
- 3) **clinical condition** at time of examination - legal and clinical implications (did nerve lesion occur at time of accident, or was it iatrogenic lesion that occurred during repair of patient's other injuries?).
 - sensory and motor components must be evaluated separately.

- motor function suffers most!
- damaged nerve *initially may appear normal* in neurological examination!

ELECTROPHYSIOLOGIC TESTING

- can support clinical suspicion of nerve injury or to evaluate nerve function if reliable neurological examination is impossible.

EMG

- the only clinically useful diagnostic test!

NEURAPRAXIA – EMG always normal!

- **denervation** changes (fibrillations and positive sharp waves) appear only **after 2-5 weeks**.
- early EMG signs of **reinnervation** - decreased insertional activity, decreased fibrillation, nascent polyphasic potentials.
Nascent polyphasic potentials - early return of solitary / few MUPs (indicative of muscle reinnervation); interpret with caution - can see with few muscle fibers reinnervated, but clinical recovery requires reinnervation of many to several hundred motor units



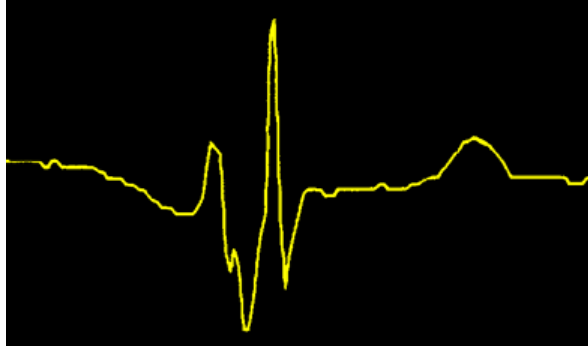

NERVE CONDUCTION STUDIES

- not helpful clinically! (initially, all injuries have conduction block and intact distal portion)

Early:

Proximal stimulation:

NEURAPRAXIA – slowing or **conduction block**.
 \geq **AXONOTMESIS** – **conduction block**.

Distal stimulation – **normal** (intact axons distal to any injury site - normal amplitude of compound muscle action potential CMAP)

Late:

Proximal stimulation:

NEURAPRAXIA – **normal** (correspond to clinical recovery).
 \geq **AXONOTMESIS** – **conduction block**.

Distal stimulation:

NEURAPRAXIA – **normal** (correspond to clinical recovery).
 \geq **AXONOTMESIS** – **conduction block**.

- reduced CMAP amplitude is observed by 7 days (wallerian degeneration).

OPTIONAL TESTING

- to rule out *bony* and *ligamentous* injuries → **radiographs**.
- for fine anatomic detail of *soft tissue*, **MRI** is much more effective than **CT**.
 - MRI can detect signal changes in denervated *muscle* as early as 4 days after injury! (useful differentiation of neurapraxic from axonotmetic injury).
 - **MR neurography** can visualize both normal and abnormal peripheral nerves.

MEDICAL TREATMENT

- initial treatment of choice in all cases except when nerve discontinuity is known (→ surgery).

- **analgesics** to control pain.
- measures to decrease endoneurial edema:
 - 1) **antivirals**
 - 2) **steroids**
 - 3) **hyperbaric oxygen (HBO)**
- **ciliary neurotrophic factor (CNTF)** enhances motor neuron survival - continues to undergo research.

SURGICAL TREATMENT

See p. Op450 >>

TREATMENT OF (PAINFUL) TRAUMATIC NEUROMA

STUMP NEUROMA:

- 1) daily ultrasound for 5-10 sessions
- 2) injection of corticosteroids or analgesics into neuroma or surrounding area
- 3) cryotherapy
- 4) continuous tight bandaging of stump.
- 5) **sharply sectioning** nerve proximal to neuroma → **embedding** freshly sectioned nerve end in adjacent deep soft tissue (surrounded by muscle).

N.B. most common cause of stump pain is **poorly fitted prosthetic socket**;
 other common cause is **spur formation** at amputated end of bone; diagnosed by palpation and x-ray; H: surgical resection

NEUROMA IN CONTINUITY:

- A) complete loss of motor function of 3-12 mo duration + intraoperative nerve action potentials show **no regeneration** across site of injury: neuroma **excised** → primary **neurorrhaphy** (or cable grafting).
- B) intraoperative nerve action potential show **recovery of function**: external or internal (interfascicular) **neurolysis**.

RESEARCH ASPECTS

Experimental Lesion Paradigms:

- A. **AXONOTMESIS** - crush injury without discontinuing nerve; easy to perform; main disadvantage: fastness of regeneration process in animals.
- B. **NEUROTOMESIS** - complete transection of whole nerve; need for technically challenging microsurgical nerve reconstruction.

BIBLIOGRAPHY for ch. "Peripheral Neuropathies" → follow this [LINK >>](#)

Viktor's NotesSM for the Neurosurgery Resident
Please visit website at www.NeurosurgeryResident.net